


# Sarcoidosis mimicking metastatic breast cancer - a case report and literature review

## Sarcoidose mimetizando câncer de mama metastático - relato de caso e revisão da literatura

Amanda Guedes Assis Dutra<sup>1</sup>, Ana Carolina Salles de Mendonça Ferreira<sup>2</sup>, Larissa Di Villeneuve Caetano Pereira Araújo<sup>2</sup>, Fernanda D'Avila Sampaio Tolentino<sup>2</sup>, Wladimir Fernandes Bezerra<sup>3</sup>, Eduarda Martins Prudente<sup>1</sup>, Thiago Guedes Assis Dutra<sup>1</sup>, Gustavo Araujo do Nascimento Santos<sup>1</sup>

### ABSTRACT

This report contains a rare case of a patient diagnosed with breast cancer and sarcoidosis concomitantly. During breast cancer treatment, routine imaging tests were performed and showed hypermetabolic thoracic and abdominal lymph nodes suggestive of neoplasia that insinuated breast cancer progression. Diagnostic investigation was carried out and an excisional lymph node biopsy confirmed sarcoidosis diagnostic. Sarcoidosis is a systemic disease of unknown etiology, characterized by non-caseating granulomas in several organs, mainly in the lungs and lymphatic system. The association with cancer has been observed in several studies, gaining focus after the sarcoidosis-lymphoma syndrome. However, granulomatous and metastatic lymph node lesions are difficult to distinguish even with modern diagnostic methods. Thus, histological verification is the only method that can be used to accurately describe the nature of this disease. As granulomatosis and breast cancer have a high incidence worldwide, its differentiation becomes an important tool in the specialists diagnostic approach.

**Keywords:** Breast neoplasms; Sarcoidosis; Carcinoma, Ductal, Breast; Mastectomy; Neoadjuvant therapy; Radiotherapy, Adjuvant.

1. Centro Universitário de Brasília - CEUB, Medicina - Brasília - DF - Brazil.
2. Grupo Oncoclínicas, Oncologia Clínica - Brasília - DF - Brazil.
3. Instituto Hospital de Base do Distrito Federal, Cirurgia Oncológica - Brasília - Distrito Federal - Brazil.

**Financial support:** No.

**Conflicts of interest:** No.

**Correspondence author:** Amanda Guedes Assis Dutra.

E-mail: amandaguedesd27@gmail.com / Alternative email, preferably institutional: amandaguedesd27@gmail.com

**Received on:** May 30, 2022 | **Accepted on:** January 27, 2023 | **Published on:** March 02, 2023

**DOI:** <https://doi.org/10.5935/2526-8732.20230354>



This is an open-access article distributed under the terms of the Creative Commons Attribution License.

## RESUMO

Este relato contém um caso raro de uma paciente diagnosticada com câncer de mama e sarcoidose concomitantemente. Durante o tratamento do câncer de mama, foram realizados exames de imagem de rotina e mostraram linfonodos torácicos e abdominais hipermetabólicos sugestivos de neoplasia que insinuavam progressão do câncer de mama. A investigação diagnóstica foi realizada e uma biópsia excisional de linfonodo confirmou o diagnóstico de sarcoidose. A sarcoidose é uma doença sistêmica de etiologia desconhecida, caracterizada por granulomas não caseosos em diversos órgãos, principalmente nos pulmões e sistema linfático. A associação com o câncer tem sido observada em diversos estudos, ganhando destaque após a síndrome sarcoidose-*linfoma*. No entanto, lesões linfonodais granulomatosas e metastáticas são difíceis de distinguir mesmo com métodos diagnósticos modernos. Assim, a verificação histológica é o único método que pode ser usado para descrever com precisão a natureza desta doença. Como a granulomatose e o câncer de mama têm alta incidência em todo o mundo, sua diferenciação torna-se uma importante ferramenta na abordagem diagnóstica do especialista.

**Descritores:** Câncer de mama; Sarcoidose; Carcinoma de mama ductal; Mastectomia; Quimioterapia neoadjuvante; Radioterapia adjuvante.

## INTRODUCTION

Sarcoidosis is a systemic inflammatory disease of undefined etiology, in which noncaseating epithelioid granulomas are found in several organs, mainly in the lungs, lymph nodes, liver, eyes and skin, but can also involve the breast tissue. Accordingly, sarcoidosis can mimic breast cancer, making the differential diagnosis very challenging.<sup>[1,2]</sup>

The first case of sarcoidosis was reported in 1877 by Jonathan Hutchinson, at the King's College Hospital in London (United Kingdom). In 1889, Ernest Besnier described the cutaneous hallmarks of chronic sarcoidosis as lupus pernio. Later, Caesar Boeck used the term sarkoid (sarcoid) for the first time when he assumed that these lesions were similar to sarcoma, but benign. Despite its long history, this disease remains enigmatic. Unidentified etiology and the multisystemic nature of the disease have made it more complex. The disease is not influenced by sex, although it is more common in adults of African-American or Scandinavian descent.<sup>[3,4]</sup>

Despite the still unknown etiology, it is currently accepted that several antigens can cause sarcoidosis, in addition to a genetic predisposition related to the regulation of the immune response and environmental agents. Various factors, including infection, genetic predisposition, and environmental factors, are involved in the pathology of the disease. Exposures to insecticides, herbicides, bioaerosols, and agricultural employment are also associated with an increased risk.<sup>[4,5]</sup>

The highest prevalence of sarcoidosis is found in Sweden (121/100,000 population), while Spain has the lowest rates in the region. In the US, the annual incidence rate is 10.9/100,000 population. In Asian countries, the disease is rarer; the prevalence of the

disease in Japan is 1-2 cases/100,000 inhabitants. In Latin America, there are few studies on the prevalence of the disease, and, in Brazil, the incidence is estimated at 10/100,000 inhabitants.<sup>[6]</sup> Clinical presentations of sarcoidosis are diverse, ranging from asymptomatic, incidental findings to organ failure. Diagnosis requires the presence of noncaseating granuloma and compatible presentations after exclusion of other identifiable causes. Spontaneous remission is frequent, so treatment is not always indicated unless the disease is symptomatic or causes progressive organ damage/dysfunction.<sup>[3]</sup>

Breast cancer is currently the neoplasm that most affects the female sex, and is configured as the cancer with the highest mortality rate in women on the planet. Breast carcinoma includes a heterogeneous collection of subtypes with histological variations, clinical presentations, treatment responses and diverse outcomes.<sup>[7,8]</sup>

The disease is one of the few tumor types in which molecular classification has successfully been used for the design of individualized therapies, leading to significant improvements in disease-specific survival. Based on comprehensive gene expression profiling, breast tumors are classified into at least three major subtypes: luminal, human epidermal growth factor receptor 2 (HER-2) positive, and basal like. Each of these subtypes has different risk factors for incidence, response to treatment, risk of disease progression, and preferential organ sites of metastases.<sup>[9]</sup>

Breast cancer has the potential for lymph node dissemination, mainly to axillary lymph nodes and/or lymph nodes of the internal mammary chain, in the thoracic region. In addition, all breast cancers have the potential for hematogenous spread to distant organs, such as the lung, liver, bones, and brain.

The risk of lymph node and/or hematogenous metastases varies according to the subtype of breast cancer and time of disease progression.<sup>[10]</sup>

The treatment of breast cancer is defined after staging, that is, defining the stage in which the disease is found. In addition, it is essential to know the subtype of the disease. In general, through the result of the pathology, including immunohistochemistry, it is possible to define the subtype of breast cancer. After staging and defining the tumor characteristics, it is possible to define the best treatment strategies, which may or may not include neoadjuvant chemotherapy, radiotherapy and/or hormone therapy.<sup>[10]</sup>

Although the diagnosis of sarcoidosis in patients with breast cancer is uncommon, it is suspected that granulomatous disease is underdiagnosed in patients with malignant neoplasms, including breast cancer.<sup>[10]</sup> Despite similar clinical manifestations, very little is known about the incidence of breast cancer with a subsequent diagnosis of sarcoidosis within a short (2-4 years) period. Much of what is known about the clinical diagnosis and chronological connection between breast cancer and sarcoidosis, is based on a few published series.<sup>[11]</sup>

Kochoyan et al. (2016)<sup>[12]</sup> has described a case of nonluminal HER-2/neu-positive breast cancer in a patient without history of sarcoidosis and initially suspected to have metastatic disease, but noncaseating epithelioid cell granulomas of sarcoidosis without tumor growth were found in 6 of 15 lymph. Therefore, the postoperative diagnosis of the patient was left breast cancer (T1N0M0), with sarcoidosis of left axillary and right supraclavicular lymph nodes.<sup>[12]</sup>

Data from Chen et al. (2015)<sup>[11]</sup> medical center with 109 patients showed that sarcoidosis preceded breast cancer in 50% of the cases, appeared after breast cancer in 25%, and occurred in tandem in 25%. All breast cancer cases were managed according to common clinical practice. In all their patients, the physical findings of a mass and palpable axillary node (in 1 patient) could be attributed to either a malignancy or an inflammatory granulomatous process. Based on their clinical cases and literature review, a histological study is recommended over imaging if sarcoidosis or breast cancer may be present. Furthermore, breast cancer is rarely associated with sarcoidosis or sarcoidosis-like reactions.<sup>[11]</sup>

A similar pathogenesis between the two diseases is suggested by the shared characteristics. Sarcoidosis usually presents in the lungs and is often accompanied by mediastinal or hilar lymphadenopathy. One of the most frequent extrapulmonary manifestations is peripheral lymph node involvement, reportedly found in 8-15% of patients. The possibility of axillary lymph node involvement in sarcoidosis poses a diagnostic challenge in the differentiation of sarcoidosis from suspected breast mass metastasis

to the lymphatic system and warrants nodal tissue sampling in all cases. Breast involvement is not common in sarcoidosis, and the diagnostic and physical findings resemble those of breast cancer. Sarcoidosis and breast masses have similar features upon palpation. Imaging is also of little value in differentiating breast involvement in sarcoidosis from breast malignancy.<sup>[11,13]</sup>

As a result, this study examined a rare case and others previously present in the literature with the main objective of improving the patient's evolution and understanding the mechanisms that must be involved in the pathogenesis of the development of sarcoidosis in patients with breast cancer.

The information contained in this work was obtained through a review of the medical record, interview with the patient, photographic record of the diagnostic methods to which the patient was submitted and a review of the literature. The study has no conflict of interest.

## CASE REPORT

CLD, female, 40 years old, hypertensive, teacher, married, mother, born in Minas Gerais (Brazil), maternal aunt with breast cancer at 50 years old and paternal uncle with neck cancer at 50 years old. Denies smoking and social drinking. Menarche at 13 years old.

The patient was diagnosed in early 2020 with right breast cancer, multicentric, localized, luminal B, and clinical stage IIA. She was treated with neoadjuvant chemotherapy from March to July 2020 (AC X 4 followed by taxol X 12 cycles), followed by right mastectomy, with immediate reconstruction, right axillary dissection on 08/29/2020, pathologic stage ypT1ycN1a. It was followed by necrosis of the areolar-papillary complex (APC), requiring reoperation on 09/25/2020.

Due to the time elapsed between the end of the chemotherapy and the surgery, it was decided to carry out new staging tests before the patient proceeded to the sequential treatment, radiotherapy. In October 2020, the patient underwent CT scans of the chest and abdomen, which revealed the presence of numerous thoracic and abdominal lymphadenopathy, suspected of disease progression.

During the period from 11/24/2020 to 12/17/2020, the patient received treatment with ionizing radiation in plastron D and drainages with a dose of 4005cGy in 15 daily fractions, daily IMRT technique, in a 6MV linear accelerator.

The PET/CT performed in 10/23/2020 (Figure 1) showed a nodule without metabolism in the left thyroid lobe and hypermetabolic lymph node enlargement with standardized uptake value (SUV) to 13.2 in the bilateral thoracic, left axillary, paratracheal, prevascular, subcarinal chains, hilar and left para-aortic, measuring up to 46x20mm. In the abdomen, there were lymph nodes with hypermetabolism (SUV:

9.1) in the celiac and portocaval chains, measuring 9.0mm in the short axis. Such hypermetabolic thoracic and abdominal lymph node disorders have become suspicious for neoplastic involvement. She was subsequently submitted to mediastinoscopy with biopsy in October/2020.

Immunohistochemistry performed on 22/27/2020 resulted in: AE/AE3 negative, CD20 and CD3 positive in lymphocytes, CD30 Ki-1 (Ber-H2) positive in rare cells, CD68 (KP1) positive in histiocytes, Ki67 (MIB-1) positive in 10% of cells, BCG negative.

Immunohistochemical panel associated with histological aspects of chronic non-necrotizing granulomatous lymphadenitis with well-formed granulomas and multinucleated histiocytes.

On biopsy, sarcoidosis was diagnosed. The patient remains without recurrence signs, maintaining zoladex and continues to be followed up with pulmonology.

## DISCUSSION

Several case reports and studies conducted over the past 4 decades have described the association between malignancy and sarcoidosis, but no definite causal relationship has been identified.<sup>[14]</sup>

Some studies have reported that an unidentified antigen processed by activated macrophages instigates an immune response regulated by T-cells and macrophages. These activated cells discharge various mediators, including cytokines, chemokines, and reactive oxygen species that may be involved in the progression of the illness.<sup>[15]</sup>

Clinically, patients could be asymptomatic like our patient, and diagnosis can be made on chest radiograph, with the most common finding being bilateral hilar lymphadenopathy (85%). Due to the diversity of the clinical picture, the diagnosis of sarcoidosis must be consolidated after excluding other possible diseases, especially those of infectious origin.<sup>[5]</sup> The diagnosis is based on criteria defined more than 20 years ago: (1) a radio clinical presentation typical or compatible; (2) the demonstration of tuberculoid granulomas without caseous necrosis; and (3) the exclusion of other granulomatosis. Differential diagnoses depend on the organs affected by the disease.<sup>[11]</sup>

Often, however, patients present with respiratory symptoms, weight loss, and fever. Most cases have a self-limiting course, but some patients develop progressive disease or fibrosis. Sarcoidosis has been known to imitate other malignant neoplasms and has been described after treatment of other tumors, including lung cancer, Hodgkin's disease, testicular cancer, osteosarcoma, melanoma, colorectal cancer, and thyroid cancer. However, there have only been rare case reports of sarcoidosis mimicking breast cancer.<sup>[3]</sup> Because of its heterogeneous manifestations and relative lack of data on treatment efficacy, managing patients with sarcoidosis is often a challenge for clinicians.<sup>[16]</sup>

The occurrence of lymphoma after the onset of sarcoidosis is called sarcoidosis- lymphoma syndrome and is more closely related to non-Hodgkin's lymphoma. The syndrome was first described by Brincker et al. (1986)<sup>[17]</sup> and in this series the risk of lymphoma was 11 times higher in the sarcoidosis compared to the one expected in the general population. Also, there is a growing number of case reports of sarcoidosis after cancer treatment.<sup>[2,17]</sup>

Sarcoidosis can occur before, during or after cancer. According to a study by Arish et al. (2017)<sup>[15]</sup> that performed a search for all patients with confirmed sarcoidosis following malignancy in their institution from 2001 to 2015. In the research, 29 patients were identified, and the most prevalent malignancies were breast cancer and lymphoma (24% each). Based on the incidence of these malignancies, the incidence of sarcoidosis was 175 times higher after lymphoma and 38 times higher after breast cancer compared to the general population. Most patients (75%) had early-stage cancer (stage I, II), and only 2 patients (7%) had recurrence of their malignancy after diagnosis of sarcoidosis. The disease was diagnosed within 5 years of malignancy in over half the patients, 76% were asymptomatic and 69% had normal PFTs. Mediastinal lymphadenopathy was present in 81% of cases, hilar lymphadenopathy in 67%, and pulmonary parenchymal involvement in 41%. Fifty percent of patients had received adriamycin, 38% cyclophosphamide, and 33% vincristine.

In cases of simultaneous sarcoidosis and malignancies, the functions of FDG-PET/CT are further limited because tumor and granulomatous tissue both uptake fluorodeoxyglucose. The maximal standardized uptake value (SUV) in patients with malignancies is significantly higher than in patients with benign diseases. Nevertheless, in patients with granulomatous processes, the maximal SUV is similar to that in patients with malignant diseases. Therefore, FDG-PET/CT scan may only be an additional diagnostic tool used to assess the extent of disease spread without differentiation between malignant and granulomatous disorders; this tool could also create diagnostic difficulties and misunderstandings in patients with such simultaneous comorbidities. Only histological verification could accurately describe the nature of the disease.<sup>[12]</sup>

A study of Grados et al. (2015)<sup>[14]</sup> based on a retrospective case study of 12 patients who developed sarcoidosis after solid cancer informed that the development of sarcoidosis appeared in the 3 years following cancer and was asymptomatic in half of the patients. The disease was also identified after a follow-up positron emission tomography computerized tomography evaluation. All patients presented lymph node involvement and half of them required systemic therapy. With a median follow-up of 73 months, no patient developed cancer relapse.



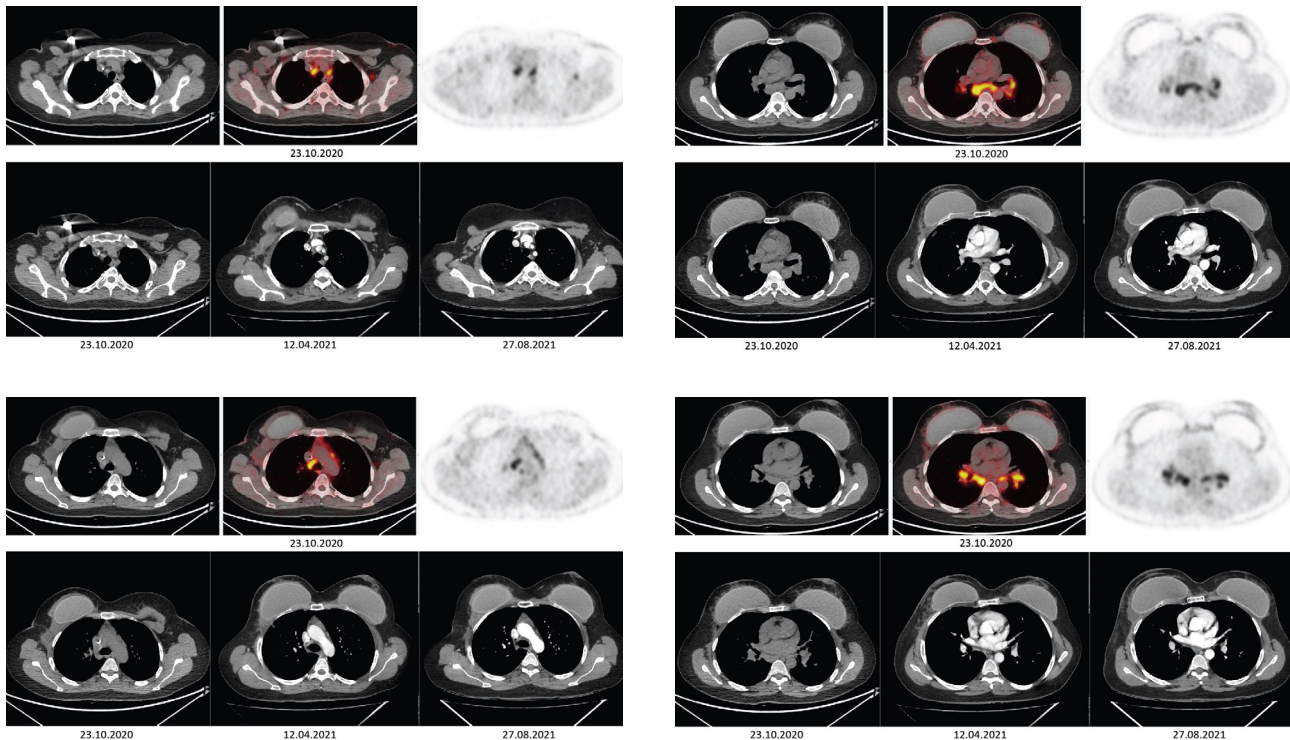

**Figure 1.** Computed tomography + PET-SCAN.

Sarcoidosis must be considered in the differential diagnosis of patients with a history of malignancy who have developed lymphadenopathy or other lesions on positron emission tomography computerized tomography.<sup>[14]</sup> Sarcoidosis occurring after cancer did not present with serious organ involvement and has a good prognosis.

The Schweitzer et al. (2017)<sup>[18]</sup> cross-sectional study was performed from January 2016 to January 2017. Among 56 subjects on their sarcoidosis registry, 10 (17,8%) subjects had a diagnosis of breast cancer prior to the onset of sarcoidosis. The mean interval time between the breast cancer diagnosis and sarcoidosis was 3.6 years, and forty percent of subjects experienced recurrence of their cancer relapse before the onset of sarcoidosis. Pulmonary sarcoidosis was found in 90% of the subjects. Their findings show a short interval of time between breast cancer and sarcoidosis and suggest that a causal mechanism may be found between the two diseases. Their observation may be an incident finding or indicate that breast cancer mediated dysregulation of the immune system may lead to granulomatous inflammation consistent with sarcoidosis. This potential association may occur directly due to alteration of the immune system due to cancer cell signaling. Their report suggests that breast cancer may be a risk for developing sarcoidosis.<sup>[18]</sup>

The high rate of sarcoid-like reaction among breast cancer patients in the literature highlights the importance of a thorough clinical investigation when sarcoid-like granulomas are found in the

context of known breast cancer to detect the possible presence of sarcoidosis. Furthermore, sarcoid-like reaction in regional lymph nodes can conceal a metastasis and needs to be carefully evaluated.<sup>[11]</sup>

The study of Lower et al. (2001)<sup>[19]</sup> reviewed the medical records of 629 women with sarcoidosis followed in the Interstitial Lung Disease Clinic at the University of Cincinnati for findings associated with breast disease. In addition, three women with breast cancer who had granulomas in proximity to their tumors were also examined. Abnormal breast examinations or mammograms were reported in 15 patients with sarcoidosis (2% of women with sarcoidosis). Breast biopsy revealed granulomas consistent with sarcoidosis in six. One of them developed breast cancer five years later. Breast cancer was identified in twelve further patients, therefore a total of thirteen patients with breast cancer were identified. Ten were diagnosed with breast cancer plus sarcoidosis: sarcoidosis preceded breast cancer in three, followed breast cancer in five, the two diseases appeared simultaneously in two. Three additional women with breast cancer were also evaluated and classified as patients with sarcoid-like reaction. Review of the mammographic and physical findings could not distinguish between sarcoidosis in the breast and breast cancer.<sup>[19]</sup>

Therefore, although the presence of both sarcoidosis and breast cancer in the same patient is rare, the differentiation between the diseases is justified, being difficult clinically and radiologically. If suspected, the association requires histological study.

## CONCLUSION

In conclusion, this case report alerts to the importance of observing the natural history of breast cancer, capacity for lymphatic dissemination. Furthermore, pay attention to possible differential diagnoses, such as granulomatous diseases. Excisional biopsy remains the most appropriate test for diagnostic confirmation, adequate management, and treatment.

## AUTHORS' CONTRIBUTIONS

AGAD	Collection and assembly of data, Conception and design, Data analysis and interpretation, Manuscript writing
ACSMF	Collection and assembly of data, Conception and design, Data analysis and interpretation, Final approval of manuscript, Provision of study materials or patient
LDVCPA	Conception and design, Final approval of manuscript, Manuscript writing
FDST	Conception and design, Final approval of manuscript
WFB	Conception and design, Data analysis and interpretation, Manuscript writing
EMP	Data analysis and interpretation, Manuscript writing
TGAD	Conception and design, Data analysis and interpretation, Manuscript writing
GANS	Data analysis and interpretation, Manuscript writing

## REFERENCES

- Jain R, Yadav D, Puranik N, Guleria R, Jin JO. Sarcoidosis: causes, diagnosis, clinical features, and treatments. *J Clin Med*. 2020 Mar;9(4):1081. DOI: <https://doi.org/10.3390/jcm9041081>
- Ravaglia C, Gurioli C, Casoni GL, Romagnoli M, Tomassetti S, Gurioli C, et al. Sarcoid-like lesion is a frequent benign cause of lymphadenopathy in neoplastic patients. *Eur Respir J*. 2013 Mar;41(3):754-5.
- Ungprasert P, Ryu JH, Matteson EL. Clinical manifestations, diagnosis, and treatment of sarcoidosis. *Mayo Clin Proc Innov Qual Outcomes*. 2019 Aug;3(3):358-75. DOI: <https://doi.org/10.1016/j.mayocpiq.2019.04.006>
- Jain R, Yadav D, Puranik N, Guleria R, Jin JO. Sarcoidosis: causes, diagnosis, clinical features, and treatments. *J Clin Med*. 2020 Apr;9(4):1081. DOI: <https://doi.org/10.3390/jcm9041081>
- El Jammal T, Pavic M, Gerfaud-Valentin M, Jamilloux Y, Sève P. Sarcoidosis and cancer: a complex relationship. *Front Med (Lausanne)*. 2020 Nov;7:594118. DOI: <https://doi.org/10.3389/fmed.2020.594118>
- Lemos-Silva V, Araújo PB, Lopes C, Rufino R, Costa CH. Características epidemiológicas de pacientes com sarcoidose na cidade do Rio de Janeiro. *J Bras Pneumol*. 2011 Aug;37(4):438-45. DOI: <https://doi.org/10.1590/S1806-37132011000400005>
- Rosmaninho A, Velho G, Caetano M, Selores M. Breast cancer: 2 case reports. *An Bras Dermatol*. 2012;87(1):123-6.
- Instituto Nacional de Câncer José Alencar Gomes da Silva (INCA). Controle do câncer de mama: conceito e magnitude [Internet]. Rio de Janeiro: INCA; 2022; [access in YEAR Mo Day]. Available from: <https://www.inca.gov.br/controle-do-cancer-de-mama/conceito-e-magnitude>
- Poliak C. Heterogeneity in breast cancer. *J Clin Invest*. 2011;121(10):3786-8. DOI: <https://doi.org/10.1172/JCI60534>
- Klevesath MB, Pantel K, Agbaje O, Provenzano E, Wishart GC, Gough P, et al. Patterns of metastatic spread in early breast cancer. *Breast*. 2013 Aug;22(4):449-54. DOI: <https://doi.org/10.1016/j.breast.2013.04.017>
- Chen J, Carter R, Maoz D, Tobar A, Sharon E, Greif F. Breast cancer and sarcoidosis: case series and review of the literature. *Breast Care (Basel)*. 2015;10(2):137-40. DOI: <https://doi.org/10.1159/000381324>
- Kochoyan T, Akhmedov M, Shabanov A, Terekhov I. Sarcoidosis imitating breast cancer metastasis: a case report and literature review. *Cancer Biol Med*. 2016;13(3):396-8. DOI: <https://doi.org/10.20892/j.issn.2095-3941.2016.0038>
- Baughman RP, Teirstein AS, Judson MA, Rossman MD, Yeager Junior H, Bresnitz Eda, et al. Case Control Etiologic Study of Sarcoidosis (ACCESS) research group. Clinical characteristics of patients in a case control study of sarcoidosis. *Am J Respir Crit Care Med*. 2001 Nov;164(10 Pt 1):1885-9. DOI: <https://doi.org/10.1164/ajrccm.164.10.2104046>
- Grados A, Ebbo M, Bernit E, Veit V, Mazodier K, Jean R, et al. Sarcoidosis occurring after solid cancer: a nonfortuitous association: report of 12 cases and review of the literature. *Medicine (Baltimore)*. 2015 Jul;94(28):e928. DOI: <https://doi.org/10.1097/MD.0000000000000928>
- Arish N, Kuint R, Sapir E, Levy L, Abutbul A, Fridlender Z, et al. Characteristics of sarcoidosis in patients with previous malignancy: causality or coincidence? *Respiration*. 2017;93(4):247-52. DOI: <https://doi.org/10.1159/000455877>
- Tolaney SM, Colson YL, Gill RR, Schulte S, Duggan MM, Schulman LN, et al. Sarcoidosis mimicking metastatic breast cancer. *Clin Breast Cancer*. 2007 Oct;7(10):804-10. DOI: <https://doi.org/10.3816/CBC.2007.n.044>
- Brincker H. The sarcoidosis-lymphoma syndrome. *Br J Cancer*. 1986 Sep;54(3):467-73. DOI: <https://doi.org/10.1038/bjc.1986.199>

18. Schweitzer MD, Salamo O, Holt G, Donna E, Mirsaeidi M. Sarcoidosis on set after breast cancer, a potential association. *Eur J Intern Med.* 2017 Oct;44:E11-E12. DOI: <https://doi.org/10.1016/j.ejim.2017.08.006>
19. Lower EE, Hawkins HH, Baughman RP. Breast disease in sarcoidosis. Sarcoidosis, vasculitis, and diffuse lung diseases. *J WASOG.* 2001 Oct;18(3):301-6.