

# Chondrosarcoma metastasis simulating a primary stomach tumor: a case report

Metástase de condrossarcoma simulando tumor primário de estômago: relato de caso

Kevyn Alisson Nascimento Gurgel<sup>1</sup>, Paulo Henrique Silva Nunes<sup>1</sup>, Davi Teixeira de Macêdo<sup>1</sup>, Clarice Sampaio Torres<sup>1</sup>, Maria do Perpetuo Socorro Saldanha da Cunha<sup>2</sup>, Diego Costa de Almeida<sup>3</sup>, Renato Mazon Lima Verde Leal<sup>3</sup>, Marcelo Leite Vieira Costa<sup>3</sup>

## ABSTRACT

Gastric tumors are an important cause of cancer deaths. The main type is the primary gastric adenocarcinoma, and rarely secondary metastatic implants can be present. A 79-years-old woman sought medical attention due to a complaint of epigastralgia, unintentional weight loss, two cases of melena in the past two months, and a prior history of a chondrosarcoma of the thigh treated 13 years before. A neoplastic lesion was detected at the stomach during evaluation, and a gastrectomy was opted as a treatment. The immunohistochemical evaluation was compatible with a chondrosarcoma metastatic implant on the stomach. The patient obtained a survival superior to 5 years after surgery. Only one case of gastric metastasis from chondrosarcoma was described in the literature. We observed a great benefit in the use of surgical resection of the gastric lesion, showing that surgery may be considered in selected individuals with chondrosarcoma metastasis.

**Keywords:** Chondrosarcoma; Gastrointestinal hemorrhage; Stomach neoplasms; Gastrectomy.

## RESUMO

Os tumores gástricos são uma importante causa de mortes por câncer. O principal tipo de tumor é o adenocarcinoma gástrico primário, e raramente implantes metastáticos secundários podem estar presentes. Mulher de 79 anos procurou atendimento médico por queixa de epigastralgia, emagrecimento não intencional, dois casos de melena nos últimos dois meses e história prévia de condrossarcoma de coxa tratado há 13 anos. Durante a avaliação foi detectada lesão neoplásica no estômago e optou-se pela gastrectomia como tratamento. A avaliação imuno-histoquímica foi compatível com implante metastático de condrossarcoma no estômago. A paciente obteve sobrevida superior a 5 anos após a cirurgia. Apenas um caso de metástase gástrica de condrossarcoma foi descrito na literatura. Observamos um grande benefício no uso da ressecção cirúrgica da lesão gástrica, mostrando que a cirurgia pode ser considerada em indivíduos selecionados com metástase de condrossarcoma.

**Descritores:** Condrossarcoma; Hemorragia gastrointestinal; Neoplasias do estômago; Gastrectomia.

1. Federal University of Ceará (UFC), Department of Surgery - Fortaleza - Ceará - Brazil.
2. Cancer Institute of Ceará, Department of Pathology - Fortaleza - Ceará - Brazil.
3. Walter Cantídio University Hospital, Department of Surgical Oncology - Fortaleza - Ceará - Brazil.

**Financial support:** none to declare.

**Conflicts of interest:** The authors declare no conflict of interest relevant to this manuscript.

**Correspondence author:** Kevyn Alisson Nascimento Gurgel.

E-mail: kevin.gurgel@gmail.com

**Received on:** July 15, 2022 | **Accepted on:** November 5, 2022 | **Published on:** January 12, 2023

**DOI:** <https://doi.org/10.5935/2526-8732.20220361>

## INTRODUCTION

Gastric cancer is recognized as a worldwide common neoplasm and commonly associated with a large number of cancer deaths.<sup>1</sup> The most common malignancies affecting the stomach are, by far, the primary tumors, with clear predominance of gastric adenocarcinoma. However, very rarely, the stomach might present as a site of metastasis, being such events usually related to systemic dissemination of melanomas and breast adenocarcinomas.<sup>2,3</sup>

Chondrosarcomas are the second most frequent bone neoplasms and usually disseminates to the lungs.<sup>4</sup> However, on rare occasions, they may develop unusual metastatic spreading, such as to the digestive tract. After careful review of the medical literature, up to date, only one study was identified reporting a chondrosarcoma metastasis to the stomach.<sup>5</sup> As a result of the lack of scientific data or guidelines, such rare event represents, thus, a challenge either for diagnosis as in establishing proper therapeutic strategies. The present report describes the case of a chondrosarcoma metastatic to the gastric wall simulating a primary stomach neoplasm.

## CASE REPORT

A 79-years-old female patient sought medical attention due to a complaint of intermittent, burning epigastralgia, which gets worse during feeding for 2 months. The epigastralgia started 2 months before presentation associated with postprandial nausea, progressive asthenia, and anorexia, in addition to two cases of melena in the period, with significant and unintentional weight loss (>10% in two months).

She was previously submitted to an excision of a chondrosarcoma in the thigh 13 years before presentation, and an excision of a moderately differentiated chondrosarcoma of the ribs associated with a left lung lobectomy 6 years before the beginning of epigastralgia. The patient denied any family history of neoplasms.

On physical examination, the patient presented with an axillary temperature of 36,9°C, a heart bitrate of 81 BPM, respiratory rate of 19 BPM and arterial blood pressure of 100x50 mmHg. On examination, she was pale, with pain on deep palpation in the left upper quadrant of the abdomen, with no signs of peritoneal irritation. There were no palpable masses or lymph node enlargement.

Through the hospitalization for investigation of the condition, she presented severe anemia (hemoglobin at the admission of 4.8g/dl), requiring blood transfusion. Upper gastrointestinal endoscopy (UGE) was requested to investigate upper gastrointestinal bleeding, which revealed a polypoid lesion with a diameter of approximately 5cm in the gastric body, and an ulcerative-infiltrative gastric lesion in the lesser curvature, in the juxtacardial region, approximately 2cm in diameter, with an area of necrosis on the surface. Polypectomy and biopsies were performed to histopathological analysis of the polypoid and ulcerative-infiltrative lesions, respectively, which showed a spindle-cell proliferation consistent with gastrointestinal stromal tumor (GIST), with high malignancy potential, requiring immunohistochemical profile to confirm (Figure 1).

Contrast-enhanced computed tomography (CT) of the abdomen was performed to stage the lesion, which revealed an expansive solid lesion, with enhancement in the topography of the hepatic hilum, in addition to a heterogeneous solid nodule with contrast uptake located in the tail of the pancreas.

Because of the severe gastrointestinal bleeding associated with the lesion, surgical treatment with abdominal exploration was proposed before the result of immunohistochemical analysis, during which a lesion in the small curvature and a lymph node block in the splenic hilum in contact with the tail of the pancreas were observed. Considering the histological aspect of a GIST with high malignant potential, a D2 total gastrectomy, with a Roux-en-Y reconstruction, in addition to caudal pancreatectomy with splenectomy were performed, without perioperative complications.



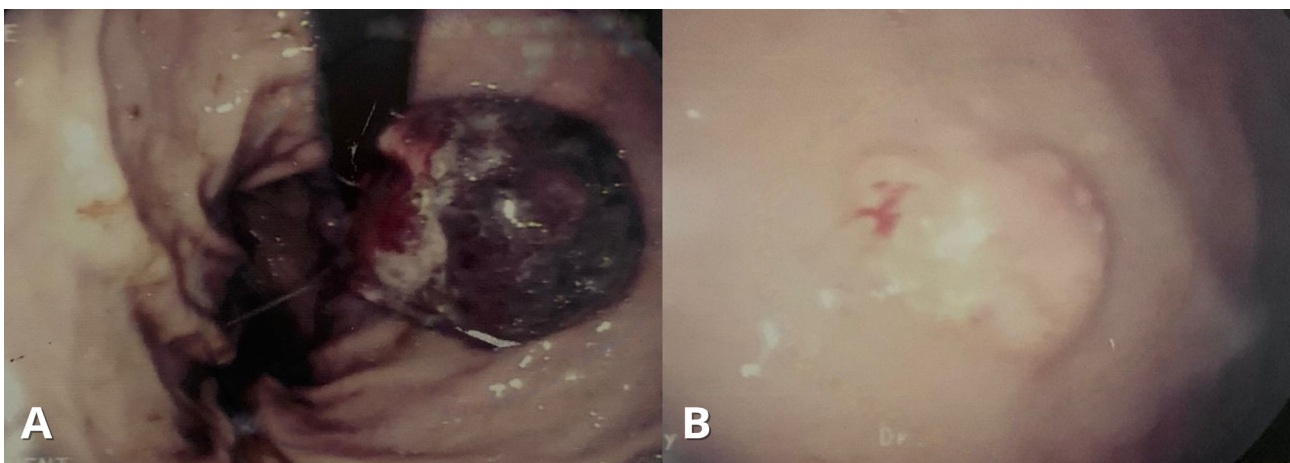

**Figure 1.** Gastric lesions at the upper gastrointestinal endoscopy. **A.** Polypoid lesion with a diameter of approximately 5cm in the gastric body; **B.** Ulcerative-infiltrative gastric lesion in the lesser curvature, with approximately 2cm in diameter and an area of necrosis on the surface.

The histopathological evaluation of the surgical specimen revealed an undifferentiated, ulcerated, sarcomatoid gastric neoplasm with osteoclast-like giant cells and formation of embryologically mature and immature tissues (Figure 2), measuring 2.0x1.5cm with infiltration of peritumoral lymphatic vessels, free surgical margins and metastasis in 7 of the 19 resected regional lymph nodes, most prominent to the group 12, in addition to a splenic nodule compromised by the tumor and infiltration of the pancreatic wall.



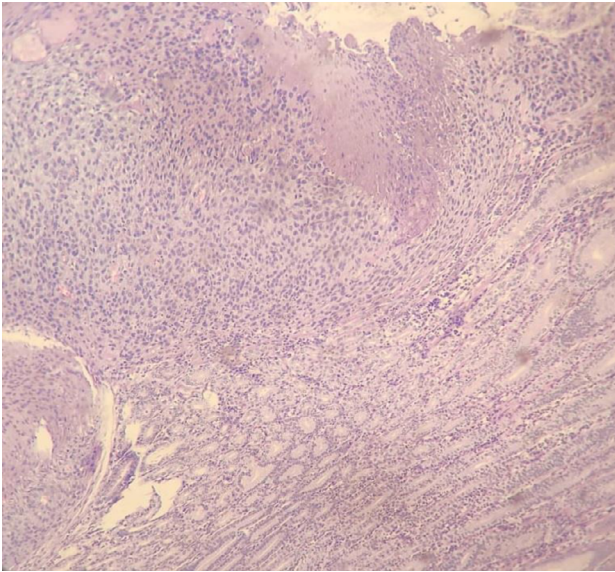

**Figure 2.** Histopathological findings. The microscopic aspect of the gastric lesion, showing atypical cell proliferation, with some giant multinucleated cells osteoclasts-like, in addition to osteoid, cartilage and bone formation.

Immunohistochemical analysis of the surgical specimen was also requested, which showed the following immunohistochemical profile: negative for S100, desmin, DOG1, cytokeratin, CD 117, CD 57, CD 34, and smooth muscle actin; and positive for vimentin, which, associated with the patient's personal history, is compatible with a metastatic chondrosarcoma implant (Table 1).

After the surgery, the patient maintained a follow-up with the oncological surgery team. A year after the gastrectomy, contrast-enhanced chest and abdomen CT scans were requested, which showed a contrast-enhanced pulmonary nodule in the right lower lobe and a solid nodule on the antimesenteric border of the ascending colon. She was referred to the clinical oncology service to evaluate systemic therapy, which was contraindicated.

The patient lost follow-up with the department, returning 5 years after the gastrectomy with a contrast-enhanced chest CT showing grouped and peripheral, hypocaptating lung masses, located in the posterosuperior portion of the left lung, in close contact with the adjacent pleura and descending aorta, in addition to non-calcified, subpleural nodules, compatible with secondary neoplastic implants.

Six years after the gastrectomy, the patient is alive, but with loss of performance status due to the secondary neoplastic implants, in treatment with the clinical oncology department.

## DISCUSSION

Chondrosarcoma is a group of primary bone neoplasms that share the capacity of producing hyaline cartilaginous tissue in its matrix.<sup>6</sup> They are classified either according to morphological patterns or to histological grades.<sup>7,8</sup> The former classify into the groups: periosteal, conventional, mesenchymal, clear cell, myxoid and undifferentiated.<sup>8</sup> Since 2020, The World Health Organization has proposed a grade stratification as follows: low (grade 1), intermediate (grade 2) and high grade (grade 3).<sup>9</sup> Both classifications have prognostic implications and may be applied together.<sup>7,8</sup> The histological grade is closely related to the risk of metastatic disease. Conventional chondrosarcoma is the most common type, characterized by an indolent behavior and low metastatic potential and associated with a low histological grade (grade 1 or 2) in up to 90% of the cases.

**Table 1.** Immunohistochemical profile of the lesion resected at gastrectomy.

ANTIBODY	CLONE	RESULT
Alpha-smooth muscle actin	1 to 4	Negative
CD 34	QBEnd 10	Negative
CD 57	TB01	Negative
CD 117	Polyclonal	Negative
Cytokeratin	AE1/AE3	Negative
DOG1	SP31	Negative
Desmin	D33	Negative
S100	Polyclonal	Negative
Vimentin	V9	Positive

In this patient with a prior history of a chondrosarcoma, the immunohistochemical profile was compatible with a secondary metastatic implant of a bone tumor.

The remaining 10% of conventional type cases are high grade lesions with a worse prognosis and high rates of metastatic spreading.<sup>6</sup>

The most common pathway of metastasis in chondrosarcomas, as well as in other sarcomas, is the hematogenous route, with the lungs, by far, being the most affected site.<sup>4,10</sup> Nevertheless, some patients may present some rare patterns of metastasis that turns into diagnostic and therapeutic challenges. Indeed, cases of metastasis to the testis, thyroid and choroid have been well described.<sup>11,12,13</sup>

Gastric neoplasms are almost entirely primary tumors, mainly represented by gastric adenocarcinomas.<sup>14</sup> However, rare cases of secondary gastric neoplasms are described in the literature, most of them of the breast, lung, renal cell cancer, and melanoma.<sup>15</sup> So far, only one case of gastric metastasis of a chondrosarcoma has been previously described in the medical literature, by Konishi et al in 1994, which makes the current report to be the second one and the first to present the therapeutic approach and follow up.<sup>5</sup>

A few aspects of stomach metastases are described in the literature, in an attempt to distinguish them from primary tumors in the absence of a conclusive histopathological report. Three morphological features on upper digestive endoscopy have been reported: masses without ulceration, submucosal masses with elevation and central ulceration, and multiple masses of varying sizes and punctual ulceration.<sup>16</sup> Even so, several other forms of presentation are described, such as infiltrating ulcers and diffusely infiltrating tumors.<sup>16</sup> These aspects support the hypothesis that only the macroscopic aspects of the upper digestive endoscopy are not enough to accurately establish the diagnosis of gastric metastases, reserving a fundamental role for biopsy.<sup>15</sup>

The histopathological aspects of chondrosarcoma vary according to the type and degree of differentiation. Atypical chondrocytes with irregular sizes and shapes can be observed, with an amount of cartilaginous matrix, number of mitotic figures, and variable cellularity, mainly in conventional chondrosarcoma.<sup>7</sup> However, morphological aspects alone may not be sufficient for the diagnosis in cases of dedifferentiated chondrosarcomas, as in the present case, in which immunohistochemistry is essential, mainly through the search for S100 protein expression. Still, establishment of other markers with greater accuracy is necessary.<sup>7</sup>

The severe gastrointestinal bleeding associated with the gastric lesion supported, in the present case, the surgical therapeutic approach. The observation of intraoperative lesions indicated the performance of a gastrectomy with lymphadenectomy, a common treatment for primary gastric neoplasms.<sup>14</sup>

Furthermore, chondrosarcoma represents a set of neoplasms with high resistance to chemotherapy and radiotherapy. Therefore, the surgical approach has a major role in the treatment of chondrosarcomas, especially the primary ones.<sup>6,7</sup>

In conclusion, a great benefit in the use of a surgical resection of the gastric lesion was observed in the present case, obtaining a resolution of the gastrointestinal bleeding and a survival of more than 5 years. Thus, in addition to the high chemotherapy and radiotherapy resistance of the chondrosarcomas, the present study supports the hypothesis that a surgical treatment may be considered in the presence of chondrosarcoma metastases in selected individuals.

## AUTHORS' CONTRIBUTIONS

kANG: Collection and assembly of data, Conception and design, Data analysis and interpretation, Final approval of manuscript, Manuscript writing, Provision of study materials or patient

PHSN: Collection and assembly of data, Final approval of manuscript, Manuscript writing

DTM: Collection and assembly of data, Final approval of manuscript, Manuscript writing

CST: Collection and assembly of data, Final approval of manuscript, Manuscript writing

ISG: Data analysis and interpretation, Final approval of manuscript, Manuscript writing

MPSSC: Collection and assembly of data, Data analysis and interpretation, Final approval of manuscript

RMLVL: Conception and design, Data analysis and interpretation, Final approval of manuscript, Manuscript writing

MLVC: Conception and design, Data analysis and interpretation, Final approval of manuscript, Manuscript writing, Provision of study materials or patient

## REFERENCES

1. Sung H, Ferlay J, Siegel RL, Laversanne M, Soerjomataram I, Jemal A, et al. Global cancer statistics 2020: GLOBOCAN estimates of incidence and mortality worldwide for 36 cancers in 185 countries. *CA Cancer J Clin*. 2021 May;71(3):209-49.
2. Almubarak MM, Laé M, Cacheux W, Cremoux P, Pierga JY, Reyal F, et al. Gastric metastasis of breast cancer: a single centre retrospective study. *Dig Liver Dis*. 2011;43(10):823-7.

3. El-Sourani N, Troja A, Raab HR, Antolovic D. Gastric metastasis of malignant melanoma: report of a case and review of available literature. *Viszeralmedizin*. 2014 Aug;30(4):273-5.
4. Mery B, Espenel S, Guy JB, Rancoule C, Vallard A, Aloy MT, et al. Biological aspects of chondrosarcoma: leaps and hurdles. *Crit Rev Oncol Hematol*. 2018 Jun;126:32-6.
5. Konishi H, Isetani K, Satoh T, Fukuda S, Kodama T, Kashima K. A case of metastatic chondrosarcoma of the stomach. *J Gastroenterol*. 1994;29(4):495-500.
6. Chow W, Frankel P, Ruel C, Araujo DM, Milhem M, Okuno S, et al. Results of a prospective phase 2 study of pazopanib in patients with surgically unresectable or metastatic chondrosarcoma. *Cancer*. 2020 Jan;126(1):105-11.
7. Chen YC, Wu PK, Chen CM, Tsai SW, Chen CF, Chen WM. Prognostic factors and survival in conventional chondrosarcoma: a single institution review. *J Chin- Med Assoc*. 2020;83(7):669-73.
8. Zając AE, Kopeć S, Szostakowski B, Spalek MJ, Fiedorowicz M, Bylina E, et al. Chondrosarcoma-from molecular pathology to novel therapies. *Cancers (Basel)*. 2021 May;13(10):2390.
9. Bovée JVMG, Flanagan AM, Lazar AJ, Nielsen GP, Yoshida A, eds. *Soft tissue and bone tumors. WHO Classification of tumours soft tissue and bone tumours*. 5 th ed. Lyon: IARC Press; 2020.
10. Dong Y, Wu W, Kang H, Xiong W, Ye D, Fang Z, et al. Risk factors of regional lymph node (RLN) metastasis among patients with bone sarcoma and survival of patients with RLN-positive bone sarcoma. *Ann Transl Med*. 2021;9(1):48.
11. Gupta R, Sharma MC, Attri S, Guleria S. Testicular metastasis of extraskeletal myxoid chondrosarcoma: report of first case. *Urology*. 2008;71(5):984.e1-e4.
12. Wu ZH, Dai JY, Shi JN, Fang MY, Cao J. Thyroid metastasis from chondrosarcoma. *Medicine (Baltimore)*. 2019 Nov;98(47):e18043.
13. Kim JM, Wong AJ, Lu AJ, Pointdujour-Lim R. Chondrosarcoma metastasis to the choroid. *Ocul Oncol Pathol*. 2019;5:234-7.
14. Johnston FM, Beckman M. Updates on management of gastric cancer. *Curr Oncol Rep*. 2019;21(8):67.
15. Weigt J, Malfertheiner P. Metastatic disease in the stomach. *Gastrointest Tumors*. 2015;2(2):61-4.
16. Kim GH, Ahn JY, Jung HY, Park YS, Kim MJ, Choi KD, et al. Clinical and endoscopic features of metastatic tumors in the stomach. *Gut Liver*. 2015 Sep;9(5):615-22.